



# Acland's Video Atlas of Human Anatomy

ディアコノ ボリス

2016年



Wolters Kluwer

# 目次

1. AclandAnatomy.comのご案内
2. AclandAnatomy.comへのアクセス
3. AclandAnatomy.comご利用について
  - トップページ
  - ビデオコンテンツ
    - ナビゲーション
    - トランスクリプト
  - 知識確認試験
  - グLOSSARY
  - A～Zインデックス

# AclandAnatomy.comのご案内

## 【 解剖標本をリアルな3D&ビデオ画像 】

- 約200体の実物の死体標本を撮影したナレーション付きビデオ328本用いて、解剖学の教育と学習をサポートするビデオアトラス。
- スマートフォンやタブレットからいつでもどこでもアクセスすることができ、簡単検索ツールやナビゲーションツールによって、授業や試験のための復習に必要なビデオのみを容易に見つけることができる。
- 合計15時間を越える解剖教育用マルチメディア

# AclandAnatomy.comの特徴

- Robert Acland博士の”Video Atlas of Human Anatomy”から、授業で検証された権威ある内容をウェブサイト用に最適化した。
- 回転するビデオ画像を用いて解剖標本をリアルな3Dで表示する。
- 非常に興味深い画像とそれに伴う音声を備え、視覚による学習者にも聴覚による学習者にも最適な、教育及び学習のツールとなっている。
- キーワード検索、アルファベット順の索引、内容リスト、参照の表示、各ビデオの「進む」／「戻る」ボタンによって、必要なビデオクリップを容易に見つけることができる。
- E-mail機能により、教官や学生は、一定数までの購読者や非購読者にビデオクリップを送信できる。
- ダウンロード可能なPDFファイルは追加の復習に有用であり、学生や患者への配布物としても使用できる。
- 内容は部位ごとの巻で構成されており、ユーザーのプログラムや授業の内容に最も関連のある身体部位を選択することができる。

# AclandAnatomy.comの目次

## Volume 1: Upper Extremity

- Shoulder
- Arm & Forearm
- Hand



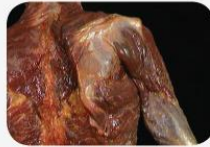

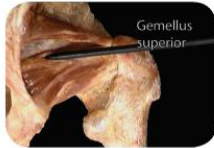

## Volume 2: Lower Extremity

- Hip
- Knee
- Leg & Ankle
- Foot

## Volume 3: Trunk

- Spine
- Musculoskeletal Structures of the Thorax
- Musculoskeletal Structures Around the Abdomen
- Musculoskeletal Structures of the Pelvis



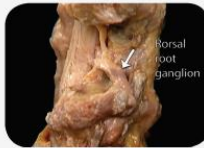

## Volume 4: Head & Neck

- Support & Movement of the Head
- Facial Skeleton & the Base of Skull
- Nasal Cavity & Surroundings
- Oral Cavity & Surroundings
- Larynx & Surroundings
- Facial Muscles & Scalp
- Brain & Surroundings
- Nerves of the Head & Neck
- Blood Vessels of the Head & Neck
- Eye & Surroundings
- Ear - *new Inner Ear content*



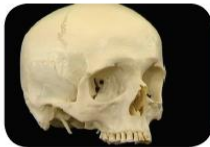

## Volume 5: Internal Organs

- Thoracic Organs
- Abdominal Organs
- Reproductive System



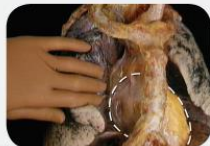

## Acland Human Anatomyの提供する 3D・ビデオ画像領域

- 上肢・下肢(筋骨格系含)
- 胴体(心血管&呼吸器含)
- 頭部・頸部(神経系含)
- 内部臓器(GI & 生殖システム含)

# AclandAnatomy.comへのアクセス

## ACLAND'S VIDEO ATLAS OF HUMAN ANATOMY

English Sign In

Wolters Kluwer

HOME VIDEOS ^ EXAMS GLOSSARY A-Z INDEX ABOUT

Search...



In Memoriam: Robert D. Acland, MBBS, FRCS (1941-2016), an innovative microsurgeon, anatomist, and educator who helped students worldwide succeed in anatomy.



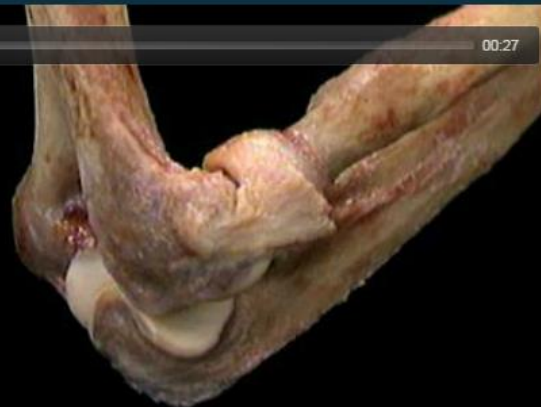

Elbow joint



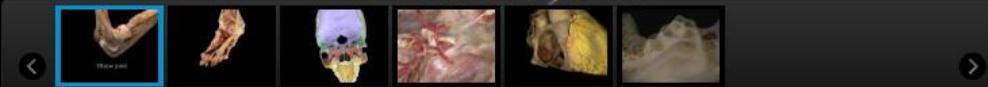

Username  
Password  
Forgot Password? Sign In

Enter an Access Code

Sign in via:  
Open Athens | Shibboleth

Subscribe Now



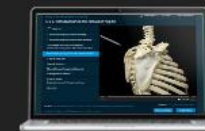

FREE TRIAL!

Start Trial

# AclandAnatomy.comのトップページ

## ACLAND'S VIDEO ATLAS OF HUMAN ANATOMY

English

Borys Diakonow

Wolters Kluwer

VIDEOS ^ EXAMS GLOSSARY A-Z INDEX ABOUT

Search...

In Memoriam: Robert D. Acland, MBBS, FRCS (1941-2016), an innovative microsurgeon, anatomist, and educator who helped students worldwide succeed in anatomy.

Welcome Borys Diakonow

### Videos



VOLUME 1  
The Upper Extremity



VOLUME 2  
The Lower Extremity



VOLUME 3  
The Trunk



VOLUME 4  
The Head and Neck



VOLUME 5  
The Internal Organs

### Exams

VOLUMES	LAST SCORE	
Volume 1: The Upper Extremity		52 Questions
Volume 2: The Lower Extremity	--- Not Started ---	68 Questions
Volume 3: The Trunk	--- Not Started ---	52 Questions
Volume 4: The Head and Neck	--- Not Started ---	60 Questions
Volume 5: The Internal Organs	--- Not Started ---	70 Questions

#### SUBSCRIPTION TYPE

AclandAnatomy: Acland's Video Atlas of Human Anatomy Full Set (1-year)

#### EXPIRES

09/15/2017 | [Renew/Upgrade](#)

Share your feedback by completing our survey

Go

# AclandAnatomy.comのビデオコンテンツ

ACLAND'S VIDEO ATLAS OF HUMAN ANATOMY

English Borys Diakonow

Wolters Kluwer



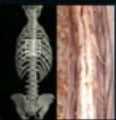


HOME VIDEOS ^ EXAMS GLOSSARY A-Z INDEX ABOUT

Search...

**In Memoriam:** Robert D. Acland, MBBS, FRCS (1941-2016), an innovative microsurgeon, anatomist, and educator who helped students worldwide succeed in anatomy.

Welcome Borys Diakonow

Videos

 <p>VOLUME 1 The Upper Extremity</p>	 <p>VOLUME 2 The Lower Extremity</p>	 <p>VOLUME 3 The Trunk</p>
 <p>VOLUME 4 The Head and Neck</p>	 <p>VOLUME 5 The Internal Organs</p>	



# AclandAnatomy.comのビデオコンテンツ

English Borys Diakonow

Wolters Kluwer

## ACLAND'S VIDEO ATLAS OF HUMAN ANATOMY

HOME VIDEOS ^ EXAMS GLOSSARY A-Z INDEX ABOUT Search... 🔍

Take an Exam on The Head and Neck

+ Support and Movement of the Head

— The Facial Skeleton and Base of Skull

- 4.2.1 Introduction to the facial skeleton and base of skull (0:40)
- 4.2.2 External features of the facial skeleton and base of skull (2:44)
- 4.2.3 Internal features of the facial skeleton and base of skull (3:23)
- 4.2.4 Frontal and zygomatic bones (3:11)
- 4.2.5 Sphenoid bones, remaining facial bones (4:53)
- 4.2.6 Openings in the base of the cranium (3:57)
- 4.2.7 Review of bones of the facial skeleton and base of skull (2:18)

+ The Nasal Cavity and its Surroundings

VOLUME 1 The Upper Extremity

VOLUME 2 The Lower Extremity

VOLUME 3 The Trunk

VOLUME 4 The Head and Neck

VOLUME 5 The Internal Organs

# AclandAnatomy.comのビデオコンテンツ

English Borys Diakonow

## ACLAND'S VIDEO ATLAS OF HUMAN ANATOMY

Wolters Kluwer

HOME VIDEOS ^ EXAMS GLOSSARY A-Z INDEX ABOUT

Search...



Volume 4: The Head and Neck > The Facial Skeleton and Base of Skull

TRANSCRIPT EMAIL

### 4.2.2 External features of the facial skeleton and base of skull

JUMP TO

Orbital cavity

Nasal cavity

Temporal fossa;  
Temporal line;  
Zygomatic arch

Infratemporal fossa

Lateral pterygoid plate;  
Medial pterygoid plate

Choanae (posterior nares)

Hard palate

Conchae (turbinate bones)



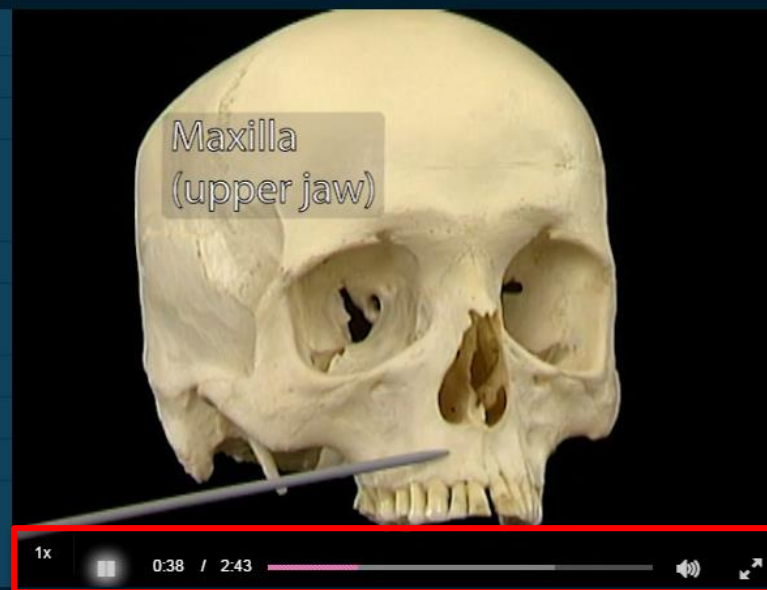

See Also [base of skull](#) | [bone plates](#) | [facial skeleton](#) | [infratemporal fossa](#) |

[medial pterygoid muscle](#) | [naris](#) | [nasal cavity](#) | [orbit](#) | [palate, hard](#) |

[rhinitis, eosinophilic non-allergic](#) | [turbinates](#) | [zygomatic arch](#)

Up Next: 4.2.3 Internal features of the facial skeleton and base of skull

Previous Video

Next Video

# AclandAnatomy.comのビデオトランスクリプト

## 4.2.2

### External features of the facial skeleton and base of skull

(2:24)

The facial skeleton consists of a number of named bones. We'll look at them individually later in this section, but we'll start by looking at the main overall features of the facial skeleton. To simplify the picture, we'll remove the mandible.

The cavity for the eye is called the orbital cavity. It's protected on the outside by the thickened orbital margin. The opening for the nose leads to the right and left nasal cavities, which are separated by the nasal septum.

The upper jaw, or maxilla bears the upper teeth. The prominence of the cheek bone leads back to this bony arch, the zygomatic arch.

The deepening hollow here is the temporal fossa. It's enclosed by this ridge, the temporal line, by the lateral orbital margin, and by the zygomatic arch. The temporal fossa contains the large temporalis muscle.

The temporal fossa is continuous with this deeper hollow, the infratemporal fossa. The walls of the infratemporal fossa are formed by this part of the base of the skull, and by the posterior part of the maxilla. The infratemporal fossa contains the pterygoid muscles, and also this part of the mandible, the coronoid process.

On the underside of the skull we come to structures that we've seen already. Here's the foramen magnum, the basilar part of the occipital bone, and the petrous part of the temporal bone.

Two thin sheets of bone project down from the base of the skull behind the maxilla. They're the pterygoid plates, lateral, and medial. Between the two medial pterygoid plates are the posterior openings of the nasal cavities, the posterior nares, or choanae.

The hard palate forms the roof of the mouth, and the floor of the nasal cavities. Here inside the nasal cavities are the conchae, or turbinate bones. We'll look inside the nasal cavity in the next section.

The posterior nares open into the nasopharynx, which lies in the space between the medial pterygoid plates, the base of the occiput, and the anterior arch of the atlas vertebra.



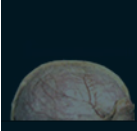
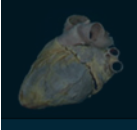
# AclandAnatomy.comの知識確認試験

English Borys Diakonow

Wolters Kluwer

## ACLAND'S VIDEO ATLAS OF HUMAN ANATOMY

Home VIDEOS ^ EXAMS GLOSSARY A-Z INDEX ABOUT Search...

	VOLUME 1 The Upper Extremity	Take an Exam on The Upper Extremity	
	VOLUME 2 The Lower Extremity	+	The Shoulder
	VOLUME 3 The Trunk	+	The Arm and Forearm
	VOLUME 4 The Head and Neck	+	The Hand
	VOLUME 5 The Internal Organs		
			

# AclandAnatomy.comの知識確認試験

English

Borys Diakonow

## ACLAND'S VIDEO ATLAS OF HUMAN ANATOMY

Wolters Kluwer

HOME VIDEOS ^ EXAMS GLOSSARY A-Z INDEX ABOUT

Search...



## Exams

Test yourself on any AclandAnatomy.com volume to which you have a subscription.

VOLUMES	LAST SCORE
Volume 1: The Upper Extremity 	52 Questions
Volume 2: The Lower Extremity	--- Not Started --- 68 Questions
Volume 3: The Trunk	--- Not Started --- 52 Questions
Volume 4: The Head and Neck	--- Not Started --- 60 Questions
Volume 5: The Internal Organs	--- Not Started --- 70 Questions

# AclandAnatomy.comの知識確認試験

## ACLAND'S VIDEO ATLAS OF HUMAN ANATOMY

English Borys Diakonow



VIDEOS ^ EXAMS GLOSSARY A-Z INDEX ABOUT

Search...

Exams

### Volume 1: The Upper Extremity

LAST EXAM TAKEN

52 QUESTIONS

NOT FINISHED LAST SCORE

6 Incorrect | 2 Correct | 44 Unanswered

12/14/2016 Review Mode

Start a New Exam

Start

#### Exam History

STARTED	COMPLETED	MODE	SCORE
12/14/2016	---	Review	---

Resume

X

# AclandAnatomy.comの知識確認試験

## Start Exam: Volume 1: The Upper Extremity



### Experience

Time Me



60

seconds per question



### Questions

53

/ 53 Questions



Target new questions



Target questions I got wrong



### Review



Check my answers immediately



Review my answers after the exam

Start Exam

# AclandAnatomy.comの知識確認試験

Exams > Volume 1: The Upper Extremity

## Volume 1: The Upper Extremity

Save Exam & Review Later

15 Incorrect | 3 Correct | 34 Unanswered



In this anterior view of the right arm and elbow, identify the nerve indicated by the arrows.

- A Axillary nerve
- B Median nerve
- C Musculocutaneous nerve
- D Radial nerve
- E Ulnar nerve

Next Question

Review the following clip for the correct answer:  
1-2-12-48 Median nerve in arm (timestamp 01:03).



# AclandAnatomy.comのグロッサリー

## ACLAND'S VIDEO ATLAS OF HUMAN ANATOMY

English

Borys Diakonow



Wolters Kluwer

HOME VIDEOS ^ EXAMS **GLOSSARY** A-Z INDEX ABOUT

Adduct



### Glossary

Many anatomic structures are still known by names given when Greek, Arabic and Latin were languages of learning. There are no accepted translations for most anatomic names, so these interesting links with the past remain in service.



type to filter



Jump to: [A](#) [B](#) [C](#) [D](#) [E](#) [F](#) [G](#) [H](#) [I](#) [J](#) [K](#) [L](#) [M](#) [N](#) [O](#) [P](#) [Q](#) [R](#) [S](#) [T](#) [U](#) [V](#) [W](#) [X](#) [Y](#) [Z](#) [↑](#)

#### A

Abduct	LATIN	<i>ab</i> , away + <i>ducere</i> , pull.
Acetabulum	LATIN	<i>acteum</i> , vinegar + <i>abrum</i> , holder. Small cup for vinegar, hence any small cup.
Adduct	LATIN	<i>ad</i> , towards + <i>ducere</i> , pull.
Adrenal	LATIN	<i>ad</i> , toward + <i>ren</i> , kidney.
Ala (alar)	LATIN	<i>ala</i> , wing.
Alveolus (alveolar)	LATIN	<i>alveolus</i> , small compartment.
Ampulla	LATIN	<i>ampulla</i> , flask.
Ansa	LATIN	<i>ansa</i> , handle.
Antecubital	LATIN	<i>ante</i> , in front; <i>cubitum</i> , elbow.
Anular	LATIN	<i>anus</i> , ring.
Appendix	LATIN	<i>ad</i> , toward; <i>pendere</i> , to hang. Hence appendage.
Arcuate	LATIN	<i>arcus</i> , bow.

### Search Results for Adduct

Showing 1 – 9 of 9



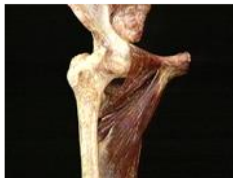

#### 2.1.7 Hip adductor muscles (3:22)

(3.22) Now we'll move on to look at the groups of muscles which produce **adduction**, and abduction at the hip. We'll look at the five adductors first. There are three named adductors, adductors magnus, brevis, and longus; and there are two other muscles which **adduct**, pectineus and gracilis. The ...

Tags: [hip joint](#), [hip muscles](#), [adductor magnus muscle](#), [adductor muscles of hip](#), [knee joint](#), [adductor longus muscle](#), [pectineus muscle](#), [adductor brevis muscle](#), [adduction](#), [gracilis muscle](#), [abduction](#)



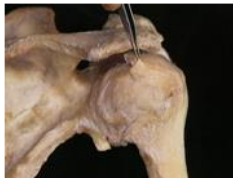

#### 1.1.4 The shoulder joint and its movements (1:43)

(1.43) Now let's look at the shoulder joint. To understand the shoulder joint, let's get acquainted with the upper half of the humerus. This is the head of the humerus. The articular surface is half of a sphere. On the anterior aspect is a well marked groove known as the bicipital groove, because the tendon of the long head of the biceps runs in it. At the proximal end of the groove are the lesser tubercle, and the greater tubercle. Because it's between two tubercles, the bicipital groove is also known as the inter-tubercular groove. Down here on the lateral aspect of the humerus, almost halfway down the bone, is a rough spot, the deltoid tuberosity. Here's the shoulder joint, also known as the gleno-humeral joint. This loose sleeve of tissue which encloses the joint is the joint capsule. The capsule doesn't hold the bones together, it's quite a weak structure. What it does is to permit movement. The structures which hold the two bones together are muscles, as we'll see. Here's the tendon of one of those muscles. Let's look at the movements that can occur at the shoulder joint. Movement forward and upward is called flexion. Movement downward and backward is called extension. Movement away from the side of the body is ab-duction. The opposite movement is ad-duction. Rotation which moves the front of the arm towards the body is internal rotation. Rotation the other way is external rotation. ...

Tags: [humerus](#), [shoulder joint](#), [shoulder region](#), [shoulder joint - range of movement](#), [range of shoulder internal rotation](#), [range of shoulder adduction](#), [range of shoulder abduction](#), [range of shoulder external rotation](#), [capsules](#), [shoulder flexion](#)

# AclandAnatomy.comのA～Zインデックス

English Borys Diakonow

## ACLAND'S VIDEO ATLAS OF HUMAN ANATOMY

Wolters Kluwer

HOME VIDEOS ^ EXAMS GLOSSARY A-Z INDEX ABOUT

Search...



### A-Z INDEX



type to filter



JUMP TO: # A B C D E F G H I J K L M N O P Q R S T U V W X Y Z ↑

A

abdomen

abdominal arteries

abdominal cavity

abdominal muscles

abdominal veins

abducent nerve

abductor digiti minimi muscle

accessory nerve

acetabulum

acromioclavicular joint

anal sphincter, external

# AclandAnatomy.comのA～Zインデックス

Borys Diakonow

## ACLAND'S VIDEO ATLAS OF HUMAN ANATOMY

 Wolters Kluwer

[Home](#) [VIDEOS](#) [EXAMS](#) [GLOSSARY](#) [A-Z INDEX](#) [ABOUT](#)

Search...



A-Z results for

## Abducent Nerve



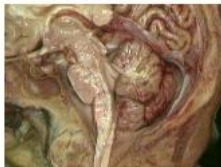

Volume 4: The Head and Neck > The Brain and its Surroundings

4.7.6 Medulla, fourth ventricle (4:48)



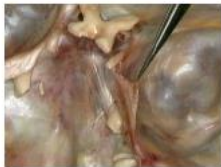

Volume 4: The Head and Neck > The Nerves of the Head and Neck

4.8.2 Oculomotor, abducent, and trochlear nerves (III, VI, VII) in the cranium (1:45)



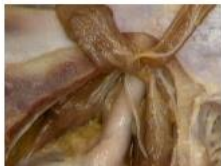

Volume 4: The Head and Neck > The Nerves of the Head and Neck

4.8.3 Oculomotor, abducent, and trochlear nerves (III, VI, VII) in the orbit (2:46)

# AclandAnatomy.comのご案内

English Borys Diakonow

Wolters Kluwer

## ACLAND'S VIDEO ATLAS OF HUMAN ANATOMY

HOME VIDEOS ^ EXAMS GLOSSARY A-Z INDEX ABOUT

Search...



### ABOUT

User Guide

Who Is It Intended For?

How The Project Began

Seeing and Learning in Three Dimensions

How the Atlas Was Made

Unique Features

VOLUME 1

The Upper Extremity

VOLUME 2

The Lower Extremity

VOLUME 3

The Trunk

VOLUME 4

The Head & Neck

VOLUME 5

The Internal Organs

Robert Acland

**In Memoriam:** Robert D. Acland, MBBS, FRCS (1941-2016), an innovative microsurgeon, anatomist, and educator who helped students worldwide succeed in anatomy.

### Who Is It Intended For?

The Video Atlas was originally intended to be used by individual medical and dental students. Because of its realism, simple language, and three-dimensional quality, the Video Atlas has become popular with students and teachers in many other fields and also with people not on a professional learning path who are looking for information about human anatomy.

#### Medical and dental students.

In first-year studies, the Video Atlas is productive and time efficient as a preview, as an adjunct to dissection, and as a review tool. It is also helpful for students who need to re-learn clinically relevant anatomy for their surgical rotations. Since surgeons in training must re-learn anatomy at many stages in their careers the Video Atlas is popular with interns and residents in surgical specialties.

#### Medical practitioners.

Practicing surgeons and physicians value the Video Atlas as a quick way to renew their anatomical knowledge, and also as a way to help their patients understand an ailment, injury, or procedure.



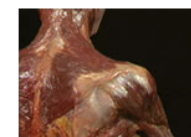

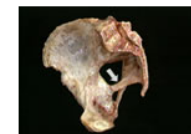

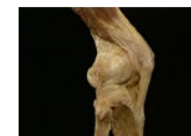

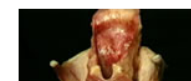

# Acland's Video Atlas of Human Anatomy

ディアコノ ボリス

2016年



Wolters Kluwer

